

JANUARY 25-27 2018 A

MARRIOTT RIVE GAUCHE & CONFERENCE CENTER
PARIS, FRANCE WWW.CACVS.ORG



RECURRENT
SUPERFICIAL VENOUS THROMBOSIS

G.FRANCO PARIS

Disclosure
Speaker name:
☐ I have the following potential conflicts of interest to report:
□ Consulting
□ Employment in industry
☐ Shareholder in a healthcare company
□ Owner of a healthcare company
□ Other(s)
■ I do not have any potential conflict of interest

- Russian Adult 35 Years Old
- HISTORY OF ANGIOLYMPHOMA OPERATED AT THE AGE OF 13
- Business Traveler
- 6 Recurrent svt left leg treated with LMWH during 5 weeks
- Normal Blood Test

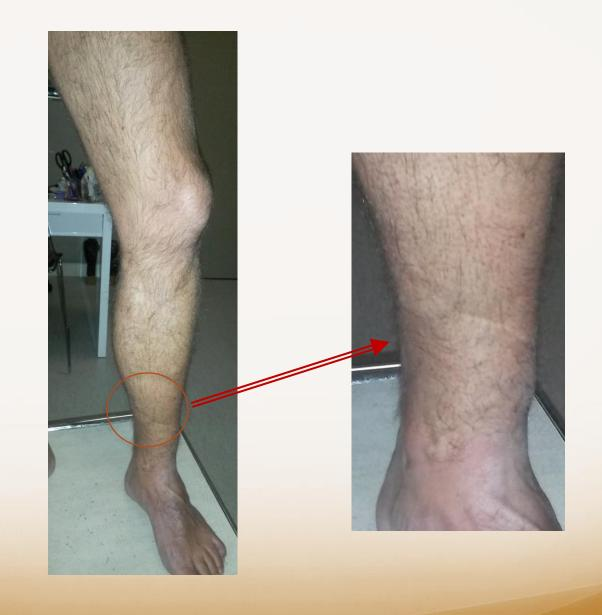

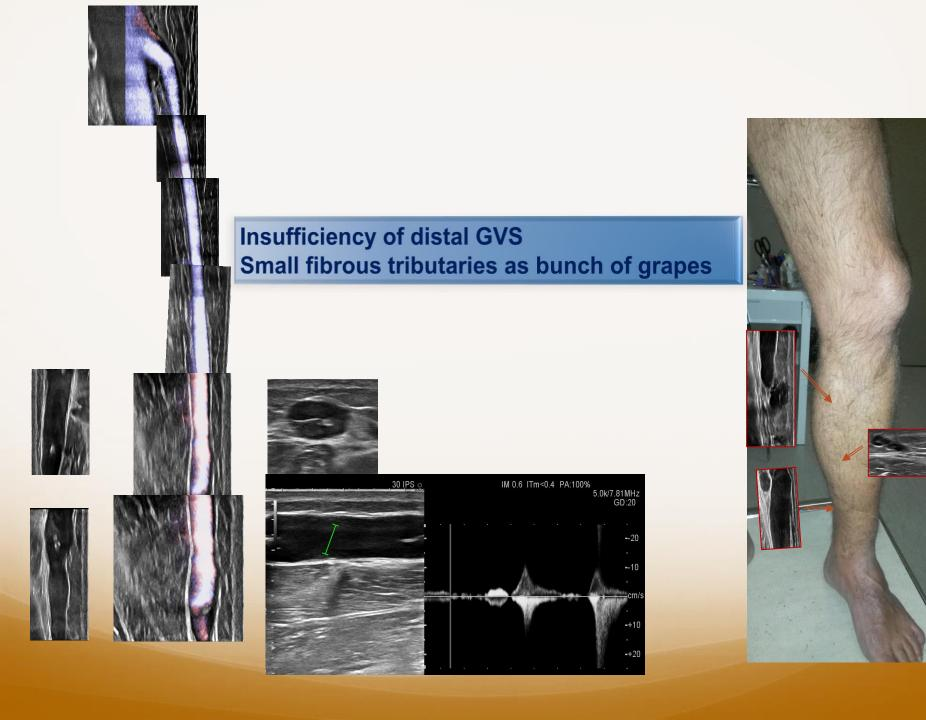

LYMPHOSCINTIGRAPHY

And

MRI

STILL MISSING

TREATMENT?

NOACs and COMPRESSION

STRIPPING

CLOSURE

FLOATING CLOT

MEDICAL HISTORY

- FIFTY YEARS OLD
- HEALTHY PATIENT
- NO MEDICAL HISTORY
- FIRST PE SIX MONTHS BEFORE
- CALF VEIN THROMBOSIS
- NOACs
- NEGATIVE RESULT OF INVESTIGATION

MEDICAL HISTORY

- PARIS NEW FLIGHT BUSINESS
- PRLEVENTION :LOVENOX
- SECOND PE

POPLITEAL FLOATTING CLOT

THROUGH TWO VALVES





